LETTERS

- Wood JL, Newton JR, Chanter N, Mumford JA. Association between respiratory disease and bacterial and viral infections in British racehorses. J Clin Microbiol. 2005;43:120–6.
- Gillespie JH, Timoney JF, editors. The genera *Staphylococcus* and *Streptococcus*. In: Hagan and Bruner's infectious diseases of domestic animals. 7th ed. Ithaca (NY): Comstock/Cornell University Press; 1981. p. 164–80.

Address for correspondence: Kyoung-Jin Yoon, Iowa State University, Department of Veterinary Diagnostic and Production Animal Medicine, College of Veterinary Medicine, 1600 South 16th St, Ames, IA 50011, USA; fax: 515-294-6619; email: kyoon@iastate.edu

Syngamoniasis in Tourist

To the Editor: *Mammonogamus laryngeus* (*Syngamus laryngeus*) is a nematode parasite found in the larynx of tropical mammals (1), especially cattle and cats and occasionally humans (2). We report a case in a 65year-old Caucasian man who visited Brazil from July 20 to September 9, 2004. The patient stayed in Rio de Janeiro and Ilhéus in northern Brazil. He ate local food, including salads, raw vegetables and fruits, and drank what he assumed was safe water.

Upon return to Portugal in September 2004, the patient experienced a cough and fever. He was seen in an emergency service and chest radiograph indicated infiltration in the left inferior lobe, the right basal hilum, and right apex. A complete blood count revealed a leukocyte count of 9,700/mm3, 81% polymorphonuclear leukocytes and 2.1% eosinophils. He was treated with antimicrobial drugs; a week later a radiograph showed bronchovascular markings. The patient failed to follow recommendations and in mid-October, he returned to the hospital

with a persistent cough and expectoration.

In late November the patient had a persistent cough with hemoptysis. He was given antimicrobial drugs; a computed tomographic scan showed an infiltration, a sequela to pneumonia, localized in the left superior lobe. Symptoms persisted, and bronchofibroscopic examination in January 2005 showed thickening of the bilateral bronchovascular bundles and discrete diffuse inflammation in the bronchial mucosa. A Y-shaped worm, moving and wrapped in viscous, bloody mucus, was seen around the right medial bronchus. A worm was seen in the left main bronchus and, upon closer examination, a male and female worm in copula were seen. The worms removed with forceps and identified as *M. laryngeus* (Figure). Eggs from the female were characteristic of the species.

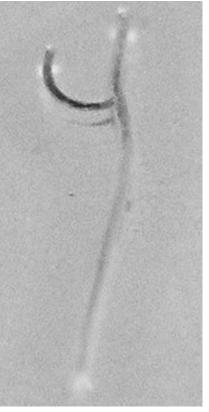

Figure. Male and female *Mammonogamus laryngeus* recovered from the bronchial mucosa.

The patient was treated with albendazole 200 mg, 3×/day for 3 days, followed by mebendazole 100 mg, 3×/day for 3 days. The cough and hemoptysis clinically improved and abated by early February.

The genus *Mammomonogamus* consists of 2 major species, *M. laryn-geus* and *M. nasicola*. The former is a parasite of the laryngotracheal region of bovids and felines, and the latter is found in the nasal fossa of bovids. *M. laryngeus* and *M. nasicola* belong to the family *Syngamidae* that contains the gapeworm of birds, *S. trachea*.

Possibly 100 human infections (3), most caused by M. larygeus, have been reported from the Caribbean Islands and South America, especially Brazil, with other reports from Australia, Canada, the United States, France, United Kingdom (4), the Philippines (2), Thailand (5), and Korea (6). Many of the cases reported outside of the Caribbean and South America were usually acquired while the patient was visiting areas where M. larygeus was endemic. Naturally infected ruminant host are found in tropical America, India, Africa, Malaysia, the Philippines, and Vietnam (7).

M. laryngeus is blood red; the males are joined permanently to the female and are characteristically Y shaped (Figure). The males are \approx 3 mm and the females are \approx 10 mm in length. The mouth opening is wide, and the buccal capsule is cup-shaped with 8–10 small teeth. The worms attach to the mucosa of the larynx in animals and cause bronchitis and cough.

The means of transmission of *M. laryngeus* is unknown but it is assumed to be similar to that of *S. trachea*, which is acquired by ingesting an embryonated egg, hatched larvae, or a paratenic host such as earthworms, snails, or arthropods. The patient in our case could have been infected by eating contaminated raw vegetation or drinking contaminated water while traveling through Brazil.

The life cycle of *M. laryngeus* is not completely known, but it is assumed to be similar to *S. trachea*, which penetrates the intestinal wall and migrates through the body of the animal to the tracheolaryngeal region (8). Eggs produced are deposited in the tracheal mucosa, swallowed, and pass in the feces.

Chronic cough and fever are the major symptoms associated with *M. laryngeus* in humans, with occasional reports of hemoptysis when the worms are in the bronchus. Worms in the larynx may cause irritation and a crawling or scratching sensation. Symptoms of asthma have been reported, and leukocytosis and eosinophilia may occur. Our patient had respiratory symptoms, persistent cough, and hemoptysis, without leukocytosis or eosinophilia.

The diagnosis of parasitosis is usually made by finding expectorated worms or visualizing by bronchoscopy and removal by forceps. Eggs may be found in sputum or feces. In our case, eggs were not found in sputum or feces.

The worms are coughed up by the patient or removed with forceps during bronchoscopy. When antihelmintics such as mebendazole and albendazole have been used, patients have reported improvement.

Although mammomonogamiasis may not be considered an emerging parasitosis, physicians should be aware of the condition especially in patients with pulmonary symptoms who visited disease-endemic areas.

Jose C. da Costa,* M.L. Delgado,* Paulo Vieira,* Abel Afonso,† Bebiana Conde,† and John H. Cross‡

*National Institute of Health, Porto, Portugal; †Hospital Center Vila Real-Peso da Regua, Porto, Portugal; and ‡Uniformed Services University of the Health Sciences, Bethesda, Maryland, USA

The opinions expressed by authors contributing to this journal do not necessarily reflect the opinions of the Centers for Disease Control and Prevention or the institutions with which the authors are affiliated.

References

- Anderson RC, Chabaud AG, Willmott S, editors. CIH keys to the nematode parasites of vertebrates, no.7. Keys to the genera of the superfamily *Strongyloidea*. Farrham Royal, Bucks, England: Commonwealth Agricultural Bureau; 1980.
- Beaver PC, Jung RC, Wayne E. Clinical parasitology. Philadelphia: Lea and Febiger; 1984.
- Nosanchuk JS, Wade SE, Landolf M. Case report of and description of parasite in *Mammomonogamus laryngeus* (human syngamosis). J Clin Microbiol. 1995;33: 998–1000.
- Cunnac M, Magnaval JF, Cayarci D, Leophonte P. A propos de 3 cas de syngamose humaine en Guadeloupe. Rev Pneumol Clin. 1988;44:140–2.
- Pipitogool V, Chaisiri K, Visetsuspakarn P, Srigan V, Maleewong W. Mammomonogamus (syngamus) laryngeus. First case report in Thailand. Southeast Asian J Trop Med Public Health. 1992;23:336–7.
- Kim HY, Lee SM, Joo JE, Na MJ, Ahn MH, Min DY. Human syngamosis: the first case in Korea. Thorax. 1998;53:717–8.
- Acha PN, Szyfres B. Mammomonogamiasis. Zoonosis and communicable diseases common to man and animals. Washington (DC): Pan American Health Organization; 2003. Scientific and Technical Publication No. 580.
- Severo LC, Conci LMA, Camargo JJP, Andre-Alves MR, Palombini BC. Syngamosis: two new Brazilian cases and evidence of possible pulmonary cycle. Trans R Soc Trop Med Hyg. 1988;82: 467–8.

Address for correspondence: John Cross, Uniformed Services University of the Health Sciences, 4301 Jones Bridge Rd, Bethesda, MD 20814, USA; fax: 301-295-1971; email: jcross@usuhs.mil

Human Angiostrongylus cantonensis, Jamaica

To the Editor: Angiostrongylus cantonensis is the most common cause of eosinophilic meningoencephalitis worldwide (1). The parasite's presence has been well documented in Jamaica in rats (definitive host) and a variety of mollusks (intermediate hosts); infections occur in humans sporadically on the island. However, the mode of transmission of infections to humans in Jamaica, where raw or undercooked mollusks are not usually eaten, is not well understood (2).

An outbreak of *A. cantonensis* occurred among American medical students vacationing in Jamaica in 2000. An epidemiologic investigation identified the probable source of infection (Caesar salad), but no biologic contaminant was determined (2). During a field investigation of *A. cantonensis*, we spoke with local farmers and vendors to identify possible routes of food contamination. While our observations were preliminary and anecdotal in nature, our findings provide valuable insight into local transmission and control of this parasite.

Humans can become infected by eating the intermediate hosts, slugs and snails, of A. cantonensis. Freshwater shrimp serve as paratenic hosts and reservoirs of infection for humans, both naturally and experimentally (3,4). Most reports of Jamaican eating practices indicate that terrestrial snails and slugs are not eaten and that shrimp and other meats are always eaten well cooked (5). However, during interviews with a farmer near Mavis Bank, a rural area outside of Kingston, and fishermen at the Coronation Market, Jamaica's largest fresh produce market, we discovered that freshwater and saltwater shrimp, as well as mussels (paratenic hosts), are occasionally eaten raw. Freshwater shrimp or mussels are eaten, particularly by men, directly from rivers and streams, and freshwater and saltwater bait shrimp are eaten by fishermen.

In Jamaica, molluscicides are routinely applied to growing vegetables such as cabbage, lettuce, and bok choy to keep snails and slugs away,