cured without valve surgery; it was cured with a 30-month antimicrobial drug regimen (10).

The role for serial serologic testing in assessing cure of *Bartonella* endocarditis is unknown. In our cases, as in a previous report (10), a drop in *Bartonella* titers occurred over a 3-year period in those who were cured, suggesting follow-up serologic testing might be useful to assess *Bartonella* endocarditis clinical cure.

Our findings suggest that a simple, inexpensive drug regimen is optimal therapy for *Bartonella* endocarditis and that serial serologic testing can confirm adequate treatment and cure. Further research is needed to validate this approach to managing *Bartonella* endocarditis.

Dr. Papineni is a Specialist Registrar in Infectious Diseases and General Medicine in the London Deanery. She is currently a clinical research fellow at the National University of Singapore with a research interest in shortening treatment of tuberculosis.

References

- Spach DH, Callis KP, Paauw DS, Houze YB, Schoenknecht FD, Welch DF, et al. Endocarditis caused by *Rochalimaea quintana* in a patient infected with human immunodeficiency virus. J Clin Microbiol. 1993;31:692–4.
- Tattevin P, Watt G, Revest M, Arvieux C, Fournier PE. Update on blood culture-negative endocarditis. Med Mal Infect. 2015;45:1–8. http://dx.doi.org/10.1016/j.medmal.2014.11.003
- Fournier P-E, Thuny F, Richet H, Lepidi H, Casalta JP, Arzouni JP, et al. Comprehensive diagnostic strategy for blood culture-negative endocarditis: a prospective study of 819 new cases. Clin Infect Dis. 2010;51:131–40. http://dx.doi.org/10.1086/653675
- Chaloner GL, Harrison TG, Birtles RJ. *Bartonella* species as a cause of infective endocarditis in the UK. Epidemiol Infect. 2013;141:841–6. http://dx.doi.org/10.1017/S0950268812001185
- Edouard S, Nabet C, Lepidi H, Fournier PE, Raoult D. *Bartonella*, a common cause of endocarditis: a report on 106 cases and review. J Clin Microbiol. 2015;53:824–9. http://dx.doi.org/10.1128/ JCM.02827-14
- Klein JL, Nair SK, Harrison TG, Hunt I, Fry NK, Friedland JS. Prosthetic valve endocarditis caused by *Bartonella quintana*. Emerg Infect Dis. 2002;8:202–3. http://dx.doi.org/10.3201/eid0802.010206
- Habib G, Lancellotti P, Antunes MJ, Bongiorni MG, Casalta JP, Del Zotti F, et al. 2015 ESC guidelines for the management of infective endocarditis. Eur Heart J. 2015;36:3075–128. http://dx.doi.org/10.1093/eurheartj/ehv319
- Raoult D, Fournier PE, Vandenesch F, Mainardi JL, Eykyn SJ, Nash J, et al. Outcome and treatment of *Bartonella* endocarditis. Arch Intern Med. 2003;163:226–30. http://dx.doi.org/10.1001/ archinte.163.2.226
- Rolain JM, Brouqui P, Koehler JE, Maguina C, Dolan MJ, Raoult D. Recommendations for treatment of human infections caused by *Bartonella* species. Antimicrob Agents Chemother. 2004;48:1921– 33. http://dx.doi.org/10.1128/AAC.48.6.1921-1933.2004
- Lesprit P, Noël V, Chazouillères P, Brun-Buisson C, Deforges L. Cure of *Bartonella* endocarditis of a prosthetic aortic valve without surgery: value of serologic follow-up. Clin Microbiol Infect. 2003;9:239–41. http://dx.doi.org/10.1046/j.1469-0691.2003.00509.x

Address for correspondence: Padmasayee Papineni, St. Thomas' Hospital, Westminster Bridge Rd, Lambeth, London SE1 7EH, UK; email: padmasayee@yahoo.co.uk

Zika Virus Infection and Prolonged Viremia in Whole-Blood Specimens

Jean Michel Mansuy, Catherine Mengelle, Christophe Pasquier, Sabine Chapuy-Regaud, Pierre Delobel, Guillaume Martin-Blondel, Jacques Izopet

Author affiliations: Centre Hospitalier Universitaire de Purpan,
Toulouse, France (J.M. Mansuy, C. Mengelle, C. Pasquier,
S. Chapuy-Regaud, P. Delobel, G. Martin-Blondel, J. Izopet);
Institut National de la Santé et de la Recherche Médicale,
Toulouse (C. Pasquier, S. Chapuy-Regaud, P. Delobel,
G. Martin-Blondel, J. Izopet); Université Paul Sabatier, Toulouse
(C. Pasquier, S. Chapuy-Regaud, P. Delobel, J. Izopet)

DOI: http://dx.doi.org/10.3201/eid2305.161631

We tested whole-blood and plasma samples from immunocompetent patients who had had benign Zika virus infections and found that Zika virus RNA persisted in whole blood substantially longer than in plasma. This finding may have implications for diagnosis of acute symptomatic and asymptomatic infections and for testing of blood donations.

 $S_{(1)}$ and fetal abnormalities (2) linked to Zika virus infections were initially reported, the World Health Organization has deemed the Zika virus outbreak a "public health emergency of international concern" and has raised Zika virus to the same level of concern as Ebola virus. In response, medical authorities from many countries have released advice and guidelines regarding prevention and diagnosis to contain the spread of this virus and guidelines regarding safety of whole blood and blood components. In August 2016, the Food and Drug Administration announced universal testing for Zika virus RNA in donated whole blood and blood components taken in the United States and its territories using a qualitative molecular assay on plasma specimens (3).

In Europe, advice on Zika virus regarding the safety of substances of human origin (4) has been applied in France since February 15, 2016. A qualitative individual molecular test for Zika virus RNA in plasma specimens is being used on whole-blood specimens from blood donors living in Guadeloupe and Martinique, 2 overseas administrative areas where Zika virus is autochthonous. Furthermore, in mainland France and in French overseas areas where no active Zika virus transmission exists, and since the beginning of the Zika virus outbreak in 2015, blood donors who have recently visited areas or countries with ongoing Zika

RESEARCH LETTERS

virus transmission are subject to a 28-day temporary deferral after their departure from these areas, a period twice the assumed maximum incubation period for Zika virus. Similarly, temporary deferral applies to blood donors who have a sex partner who has been recently infected or potentially exposed to a confirmed or suspected Zika virus infection within the previous 3 months.

We report results from a 2016 longitudinal follow-up of Zika virus RNA quantification in EDTA whole-blood and plasma samples taken from 5 immunocompetent patients (2) men, 33 and 70 years of age, and 3 women, 55, 58, and 67 years of age) and results from a point-to-point comparison of Zika viral loads on both EDTA whole-blood and corresponding plasma samples (27 pairs). We extracted RNA by using the MagNA Pure 96 instrument with the DNA and Viral NA Small Volume Kit (Roche Diagnostics, Meylan, France) (input and output volumes 200 and 100 µL). We quantified RNA by using the RealStar Zika RNA RT-PCR kit 1.0 (Altona Diagnostics GmbH, Hamburg, Germany) (limit of selection 2.48 log copies/mL). We always successfully detected the manufacturer's internal control. All samples were collected from patients who had returned from the Caribbean or South and Central America and had had a benign form of Zika virus infection.

Results from the follow-up (18 whole-blood and 21 plasma samples) showed that the median duration of Zika virus was 22 (range 14–100) days in whole blood and 10 (range 7–37) days in plasma (p = 0.058). Mean viral loads of positive samples were 3.39 log copies/mL in whole blood (n = 13) and 2.52 log copies/mL in plasma

(n = 6; p = 0.001). Viral loads in the last positive samples varied from 2.7 to 3.9 log copies/mL in whole blood and 2.2 to 2.8 log copies/mL in plasma (p = 0.06). Wholeblood samples from 2 patients remained positive at 14 and 63 days after their plasma samples had become negative (Figure, panel A).

The point-to-point comparison (18 pairs from the follow-up and 9 additional pairs) showed that Zika virus RNA was quantifiable in 23 whole-blood specimens but in only 10 plasma samples. Mean viral load was 3.50 (range 2.75–4.17) log copies/mL in whole blood and 3.01 (range 2.21–4.10) log copies/mL in plasma (p < = 0.018) (Figure, panel B).

These data show that Zika virus RNA persisted in whole blood after it disappeared in plasma. Similar results have been reported previously for West Nile virus, also a member of the *Flaviviridae* family (5,6), and for Zika virus with a qualitative in-house PCR (7).

Our data have 3 main consequences. First, for acute symptomatic infection, the use of whole blood extends the period of diagnosis. Second, for asymptomatic infections with a high likelihood of low viral load, virus detection in plasma might be less sensitive than detection in wholeblood specimens. Third, according to our data that show that viremia can persist for >28 days after symptom onset, recommendations used to reduce the risk for Zika virus transmission through blood or blood components should be modified. Potential options such as extending the deferral period or testing blood donations for Zika virus RNA in whole blood should be considered.

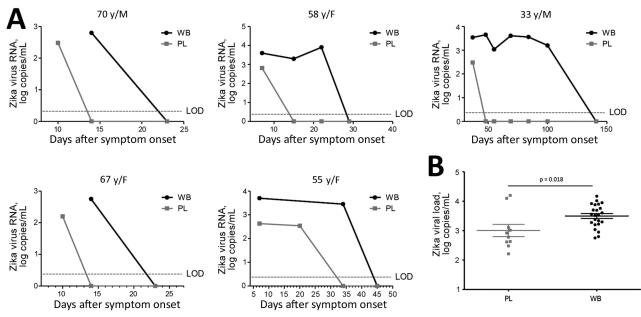

Figure. A) Zika virus viremia in whole blood and plasma from 5 immunocompetent patients in France (identified by sex and age, y) who had traveled to Central or South America or the Caribbean. B) Zika viral load in whole-blood (n = 23) and plasma (n = 10) samples from a point-to-point comparison of positive samples. Horizontal lines indicate mean ± SE. LOD, limit of detection; PL, plasma; WB, whole blood.

Overall, our data show that use of whole-blood specimens is much more sensitive than use of plasma samples to detect Zika virus RNA. These data could be useful in recommending the use of whole blood instead of plasma for the molecular diagnosis of acute symptomatic and asymptomatic Zika virus infections and for the safety of whole blood and blood components from donors, as well as for the safety of organs, tissues, and cells from deceased and living donors.

Acknowledgment

We thank Isabelle Da Silva for her technical assistance.

Dr. Mansuy is a medical virologist at the University Hospital of Toulouse, France. His research interests include emerging viral diseases and respiratory and enteric viruses.

References

- Oehler E, Watrin L, Larre P, Leparc-Goffart I, Lastere S, Valour F, et al. Zika virus infection complicated by Guillain-Barre syndrome—case report, French Polynesia, December 2013. Euro Surveill. 2014;19:20720. http://dx.doi.org/10.2807/ 1560-7917.ES2014.19.9.20720
- Schuler-Faccini L, Ribeiro EM, Feitosa IM, Horovitz DD, Cavalcanti DP, Pessoa A, et al.; Brazilian Medical Genetics Society–Zika Embryopathy Task Force. Possible association between Zika virus infection and microcephaly—Brazil, 2015. MMWR Morb Mortal Wkly Rep. 2016;65:59–62. http://dx.doi.org/10.15585/mmwr.mm6503e2
- US Department of Health and Human Services Food and Drug Administration Center for Biologics Evaluation and Research. Revised recommendations for reducing the risk of Zika virus transmission by blood and blood components—guidance for industry [cited 2016 Jul 30]. https://www.fda.gov/downloads/ BiologicsBloodVaccines/GuidanceComplianceRegulatoryInformation/ Guidances/Blood/UCM518213.pdf
- European Center for Disease Prevention and Control. ECDC scientific advice: Zika virus and safety of substances of human origin. A guide for preparedness activities in Europe [cited 2016 Aug 30]. http://ecdc.europa.eu/en/publications/_layouts/forms/ Publication_DispForm.aspx?List=4f55ad51-4aed-4d32-b960af70113dbb90&ID=1527
- Lanteri MC, Lee TH, Wen L, Kaidarova Z, Bravo MD, Kiely NE, et al. West Nile virus nucleic acid persistence in whole blood months after clearance in plasma: implication for transfusion and transplantation safety. Transfusion. 2014;54:3232–41. http://dx.doi.org/10.1111/trf.12764
- Rios M, Daniel S, Chancey C, Hewlett IK, Stramer SL. West Nile virus adheres to human red blood cells in whole blood. Clin Infect Dis. 2007;45:181–6. http://dx.doi.org/10.1086/518850
- Lustig Y, Mendelson E, Paran N, Melamed S, Schwartz E. Detection of Zika virus RNA in whole blood of imported Zika virus disease cases up to 2 months after symptom onset, Israel, December 2015 to April 2016. Euro Surveill. 2016;21:30269. http://dx.doi.org/10.2807/1560-7917.ES.2016.21.26.30269

Address for correspondence: Jean Michel Mansuy, Laboratoire de Virologie, Institut Fédératif de Biologie, 330 avenue de Grande Bretagne, TSA 40031, 31059 Toulouse CEDEX 9, France; mansuy.jm@chu-toulouse.fr

Severe MRSA Enterocolitis Caused by a Strain Harboring Enterotoxins D, G, and I

Marco Bergevin, Alain Marion, David Farber, George R. Golding, Simon Lévesque

Author affiliations: Cité de la Santé de Laval, Laval, Québec, Canada (M. Bergevin, A. Marion, D. Farber); National Microbiology Laboratory, Public Health Agency of Canada, Winnipeg, Manitoba, Canada (G.R. Golding); Laboratoire de Santé Publique du Québec, Institut National de Santé Publique du Québec, Sainte-Anne-de-Bellevue, Québec, Canada (S. Lévesque)

DOI: http://dx.doi.org/10.3201/eid2305.161644

We describe a case of methicillin-resistant *Staphylococcus aureus* (MRSA) enterocolitis in a healthy adult with previous antibiotic exposure. Colonoscopy revealed diffuse colitis and mild ileitis without ulceration. Stool cultures demonstrated abundant growth of MRSA and absent normal flora. Oral vancomycin treatment was effective and seems to be the consensus choice for therapy.

S taphylococcus aureus was recognized as a cause of antibiotic-associated colitis (AAC) in the mid-20th century (1,2). Clostridium difficile was later identified as the primary cause of AAC, and appreciation of *S. aureus* as a potential etiology declined (2). Methicillin-resistant *S. aureus* (MRSA) has also been implicated as a cause of AAC, with most reports coming from Japan. We report a case of MRSA enterocolitis in Canada caused by a strain harboring multiple enterotoxins.

In 2014, a 22-year-old woman sought care after 10 days of acute and profuse diarrhea, abdominal cramping, nausea, and weight loss of 5 lbs. She had 10–30 bowel movements a day and had observed blood-tainted stool. The patient reported a history of migraine and depression but was otherwise healthy. She worked in a pet store and had not been hospitalized. In the previous 2 months, she had been treated for chlamydia with a single course of azithromycin and cefixime. Subsequently, she received a 10-day course of azithromycin followed by 10 days of moxifloxacin for bronchopneumonia. Her family history revealed Crohn's colitis in her father.

The patient was afebrile; blood pressure was 104/58 mm Hg and pulse 91 bpm. Her abdomen was soft without rebound tenderness. Laboratory test results revealed a normal leukocyte count but a C-reactive protein level of 76 mg/L. Her initial diagnosis was with bacterial enteritis, and she was sent home with an order for stool cultures and oral ciprofloxacin to be started after stool collection. On