Article DOI: http://doi.org/10.3201/eid3002.230986

EID cannot ensure accessibility for supplementary materials supplied by authors. Readers who have difficulty accessing supplementary content should contact the authors for assistance.

Staphylococcus succinus Infective Endocarditis, France

Appendix

Appendix Table. Antibiotic susceptibility testing according to EUCAST V12.0*

| | | | | Nantes in- | Nantes | Lyon in- | Lyon in- | |
|-----------------------------|------------------|------------------------------|-----------------|--------------------------|------------------------|--------------------------|--------------------------|---------------------------------|
| Test | Antibiotics | Interpretation (MIC mg/L) | Abbott PLP2a | house PCR <i>mecA</i> | Cepheid <i>mecA</i> | house PCR <i>mecA</i> | house PCR <i>mecC</i> | Lyon WGS analysis |
| AST-P335 bioMérieux card | Cefoxitin screen | Positive | | | | | | |
| | Oxacillin | [R] (0.5) | Negative | Negative | Negative | Negative | Negative | No <i>mec</i> , no SSCmec |
| | Kanamycin | S (<4) | | | | | | |
| | Gentamicin | S (<0.5) | | | | | | |
| | Levofloxacin | I (0.5) | | | | | | |
| | Vancomycin | S (2) | | | | | | |
| | Erythromycin | Ř | | | | | | |
| | Clindamycin | R | | | | | | |
| | Fusidic Acid | S (<0.5) | | | | | | |
| | Trimethoprim/ | S (<10) | | | | | | |
| | sulfamethoxazole | () | | | | | | |
| | Fosfomycin | R | | | | | | |
| | Tetracyclin | S (<1) | | | | | | |
| | Linezolid | S (<2) | | | | | | |
| | Rifampicin | S (Ò.03́) | | | | | | |
| MIC strip test | Ceftobiprole | S (0.5) | | | | | | |
| | Ceftaroline | S (Ò.19́) | | | | | | |

*WGS data. The data for this study have been deposited in the European Nucleotide Archive (ENA) at EMBL-EBI under accession number PRJEB66420 (https://www.ebi.ac.uk/ena/browser/view/PRJEB66420). Characterization of the SCC elements was performed by searching for ISSs characteristic of SCC elements and associated direct and inverted repeats.

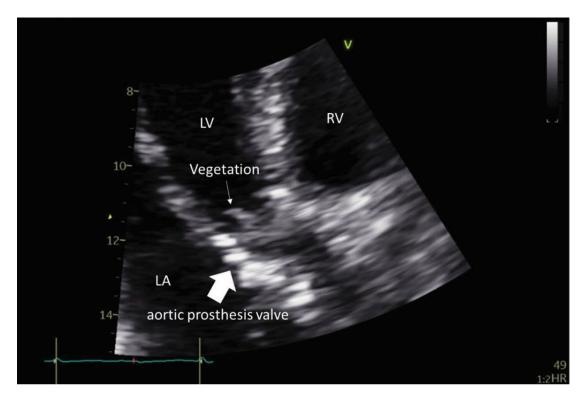

Appendix Figure. Transthoracic echocardiogram. Image shows vegetation on the aortic valve bioprosthesis. LA, left atrial; LV, left ventricle; RV, right ventricle.